1. Routine 3 weeks soft tissue healing but distal root retained as referring dentist did not remove.

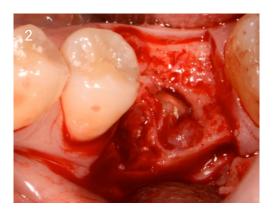

2. Retained root prior to removal.



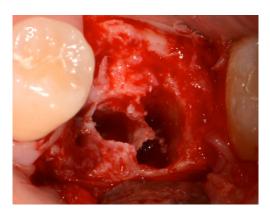

3. Showing osteotomy into the bifurcation bone.



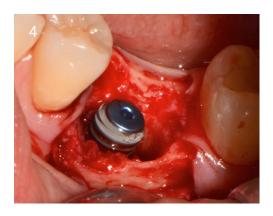

4. Cover screw fitted, defect visible.



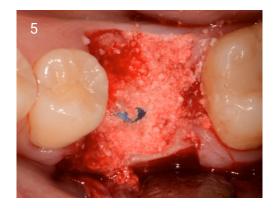

5. Site cleaned and grafted with EthOss®.



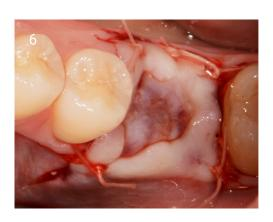

6. Suture closed - no collagen membrane.

Ethoss Regeneration Ltd 8 Ryefield Court, Silsden, BD20 0DL, UK

A biphasic matrix for true bone regeneration. Built in membrane function, high graft stability. www.ethoss.dental • info@ethoss.dental



7. At loading, 12 weeks later showing retention of dimensions.



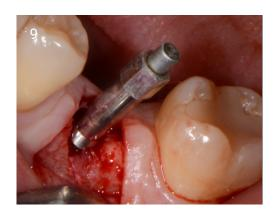

9. Osstell reading taken, 78 ISQ.



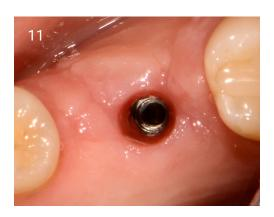

11. Soft tissue healed.

LOWER MOLAR CASE STUDY



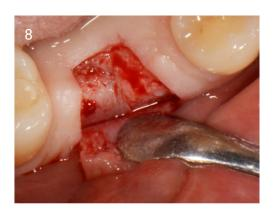

8. Another flap needed, bone growth covering implant. Use round bur to uncover implant.



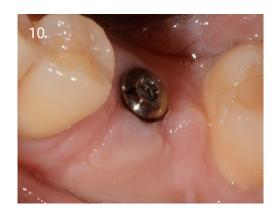

10. Healing cap, 10 days healing.



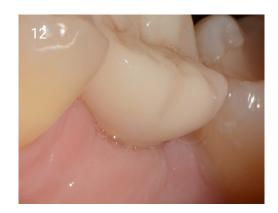

12. Close up of soft tissue after 1 year.

Ethoss Regeneration Ltd8 Ryefield Court, Silsden, BD20 0DL, UK www.ethoss.dental • info@ethoss.dental